Tc-99m phytate lymphoscintigraphy: An excellent method for diagnosis of underlying cause of chylous ascites

Somayeh Ghahremani¹, Susan Shafiee¹, Mahsa Sabour¹, Ahmad Bazrafshan², Ramin Sadeghi¹

¹Nuclear Medicine Research Center, Mashhad University of Medical Sciences, Mashhad, Iran ²Neonatal Research Center, Mashhad University of Medical Sciences, Mashhad, Iran

(Received 23 February 2016, Revised 1 May 2016, Accepted 1 May 2016)

ABSTRACT

We reported a 14 months old boy referred for evaluation of chylous ascites to our nuclear medicine department. Tc-99m Phytate was injected subcutaneously in his calves and whole body images as well as abdominal SPECT were performed. The SPECT images could localize an area of several intestinal lymphangiomata in the abdominal region. The abnormal region was surgically resected and the patient ascites symptoms subsided consequently.

Key words: Lymphoscintigraphy; Chylous ascites; SPECT

Iran J Nucl Med 2016;24(2):150-153

Published: July, 2016 http://irjnm.tums.ac.ir

Corresponding author: Dr. Ramin Sadeghi, Nuclear Medicine Research Center, Mashhad University of Medical Sciences, Mashhad, Iran. E-mail: sadeghir@mums.ac.ir

INTRODUCTION

Lymphoscintigraphy is a non-invasive method for evaluation of the lymphatic system [1-3]. In addition to sentinel node mapping [4, 5], this technique can be used for lymphedema detection and evaluation [6]. Congenital malformations of the lymphatic systems are among the best targets for lymphoscintigraphic evaluation [7, 8].

In the current case report, we presented a 14 months old boy referred for evaluation of chylous ascites. Correct diagnosis was achieved by lymphoscintigraphy of the patient.

Procedures followed were in accordance with the ethical standards of the local ethical committee of Mashhad University of Medical Sciences and with the Helsinki Declaration of 1975, as revised in 2008.

CASE REPORT

A 14 months old boy was referred to our department with a history of chylous ascites since his 3 month of age. Abdominal ultrasonography reported a large multiloculated cystic mass on the left side of the

abdomen. Analysis of the ascites fluid had confirmed the presence of chyle in the abdominal cavity.

Lymphoscintigraphy was done in order to localize the cause of chylous ascites. $500~\mu Ci$ of 99mTc-Phytate was injected in each calf subcutaneously. Immediately after injection of the radiotracer, dynamic imaging of the abdomen was performed (60 sec/frame for 15 minutes) using a dual head gamma camera equipped with low energy high resolution collimator and Tc-99m photopeak.

Dynamic images showed a suspicious faint activity in the upper part of the abdomen (arrow in Figure 1).

One hour after injection, planar imaging was performed in anterior, posterior and lateral views (10 min/view from the abdomen). The spot image showed faint activity in the upper abdomen (arrow in Figure 2). Bone marrow and growth plates are also visible due to Tc-99m Phytate uptake [2].

SPECT imaging was done 2 hours post injection (64 steps, 40 second/step, 128×128 matrix processed by iterative method). SPECT images showed a localized abnormal accumulation of tracer in the upperabdomen with an inclination to the left side (arrows in Figure 3).

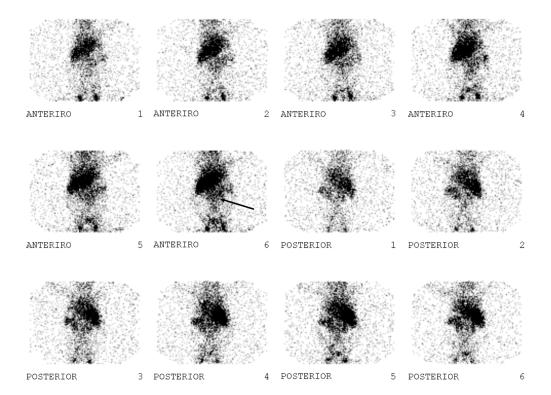

Fig 1. Dynamic images of the patient. Note a mild increased uptake in the mid-abdominal area (arrow).

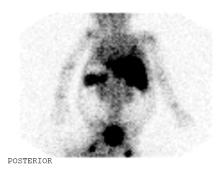

Fig 2. Anterior/Posterior spot images of the patient. Mild increased activity is also apparent on the spot view images (arrow). Tc-99m Phytate uptake is visible in the bone marrow and growth plates.

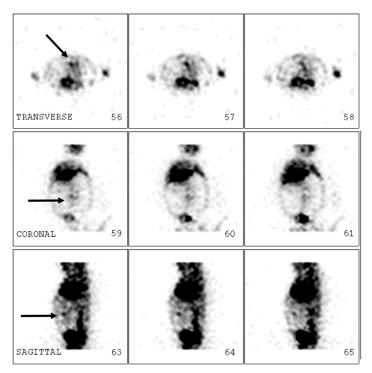

Fig 3. Reconstructed SPECT images of the patient. Abnormal activity in the mid-abdomen is obviously visible (arrows)

The patient underwent surgery and several intestinal lymphangiomata were detected in the jejunal part of the small intestine corresponding to the SPECT findings. The abnormal lymphatic tissue was resected and the patient remained without ascites post-surgically.

DISCUSSION

Chylous ascites is a rare form of ascites with incidence of 1 in 20000 admission in the large hospitals [9, 10]. This incidence has increased in recent years which can be due to availability of diagnostic tools as well as prolonged survival of patients with abdominal cancers. Chylous ascites is divided to two major categories according to

underlying causes: Traumatic and nontraumatic [11, 12].

Chylous ascites is an uncommon disease especially in childhood. The most common cause of chylous ascites in the infants and children is congenital abnormalities [13]. Many diagnostic methods are used for evaluation and confirming this condition such as: ultrasonogrphy, CT scanning, analysis of ascites fluid, lymphangiography and laparoscopy [10, 11, 14].

Lymphangiomatosis is a rare lymphatic disease which can be limited to a specific organ or involve a more generalized process. In the gastrointestinal system, lymphangiomatosis can cause protein losing, ascites, intestinal obstruction, etc. As it is rare disease with no specific symptoms and signs, misdiagnosis and delayed in diagnosis is very usual. Definitive diagnosis requires a thorough medical history and physical examination as well as imaging such as lymphoscintigraphy [15, 16].

Lymphoscintigraphy is an excellent method for diagnosis and localization of lymphatic leakage in chylous ascites in pediatric as well as adults patients [17], as this functional method no adverse effect has been reported. In addition, lymphoscintigraphy is also well accepted by the patients [3, 18-22]. Although planar images can localize the abnormality, SPECT (especially SPECT/CT) imaging is a superior method for this purpose [17]. Lymphoscintigraphy can help surgeons to define the best plan of surgery and assess the response to treatment too [10].

CONCLUSION

In conclusion, lymphoscintigraphy is an available non-invasive method for localization of abnormalities underlying chylous ascites. Although planar imaging can be of use, SPECT imaging is more advantageous with higher accuracy in localization of pathologies such as intestinal lymphangiomata.

REFERENCES

- Kim H, Shin MJ, Kim SJ, Kim IJ, Park I. The relation of visualization of internal mammary lymph nodes on lymphoscintigraphy to axillary lymph node metastases in breast cancer. Lymphat Res Biol. 2014 Dec;12(4):295-300
- Ravari H, Sadri K, Sadeghi R. Growth plate uptake of Tc-99m-phytate on lymphoscintigraphy images. Lymphat Res Biol. 2015 Mar;13(1):59-61.
- Dylke ES, Kilbreath SL, Ward LC. Reliability of lymphoscintigraphy. Lymphat Res Biol. 2015 Sep;13(3):227.
- Aliakbarian M, Memar B, Jangjoo A, Zakavi SR, Reza Dabbagh Kakhki V, Aryana K, Forghani MN, Sadeghi R. Factors influencing the time of sentinel node visualization in breast cancer patients using intradermal injection of the radiotracer. Am J Surg. 2011 Aug;202(2):199-202.
- Sadeghi R, Forghani MN, Memar B, Abdollahi A, Zakavi SR, Mashhadi MT, Raziee HR, Tavassoli A, Kakhki VR. Comparison of pre-operative lymphoscintigraphy with inter-operative gamma probe and dye technique regarding the number of detected sentinel lymph nodes. Hell J Nucl Med. 2009 Jan-Apr;12(1):30-2.
- Sadeghi R, Kazemzadeh G, Keshtgar M. Diagnostic application of lymphoscintigraphy in the management of lymphoedema. Hell J Nucl Med. 2010 Jan-Apr;13(1):6-10.
- Bellini C, Villa G, Sambuceti G, Traggiai C, Campisi C, Bellini T, Morcaldi G, Massocco D, Bonioli E, Boccardo F. Lymphoscintigraphy patterns in newborns and children with congenital lymphatic dysplasia. Lymphology. 2014 Mar;47(1):28-39.

- Kim YH, Choi JY, Kim YW, Kim DI, Do YS, Hwang JH, Hyun SH, Lee KH, Kim BT. Characterization of congenital vascular malformation in the extremities using whole body blood pool scintigraphy and lymphscintigraphy. Lymphology. 2009 Jun;42(2):77-84.
- Halkic N1, Abdelmoumene A, Suardet L, Mosimann F. Postoperative chylous ascites after radical gastrectomy. A case report. Minerva Chir. 2003 Jun;58(3):389-91.
- Al-Busafi SA, Ghali P, Deschênes M, Wong P. Chylous Ascites: Evaluation and Management. ISRN Hepatology. 2014;240473.
- Aalami OO, Allen DB, Organ CH Jr. Chylous ascites: a collective review. Surgery. 2000 Nov;128(5):761-78.
- Huang Q, Jiang ZW, Jiang J, Li N, Li JS. Chylous ascites: treated with total parenteral nutrition and somatostatin. World J Gastroenterol. 2004 Sep 1;10(17):2588-91.
- Cochran WJ, Klish WJ, Brown MR, Lyons JM, Curtis T. Chylous ascites in infants and children: a case report and literature review. J Pediatr Gastroenterol Nutr. 1985 Aug;4(4):668-73.
- 14. Ahadi M, Tehranian S, Memar B, Vossoughinia H, Salari M, Eskandari E, Farzanehfar M, Sadeghi R. Diagnostic value of carcinoembryonic antigen in malignancy-related ascites: systematic review and meta-analysis. Acta Gastroenterol Belg. 2014 Dec; 77(4):418-24.
- Lin RY, Zou H, Chen TZ, Wu W, Wang JH, Chen XL, Han QX. Abdominal lymphangiomatosis in a 38-year-old female: case report and literature review. World J Gastroenterol. 2014 Jul 7;20(25):8320-4.
- Blei F. Lymphangiomatosis: clinical overview. Lymphat Res Biol. 2011;9(4):185-90.
- Blei F. Update March 2015. Lymphat Res Biol. 2015;13(1):66-73.
- Oh JK, Yoon HE, Chung YA. Lymphoscintigraphic demonstration of chyle leak after kidney transplantation and gamma camera detection of radioactivity in chylous aspirate. Clin Nucl Med. 2014 Aug;39(8):760-1.
- Kazemzadeh GH, Sadeghi R, Ebrahimi E, Rad MA. A successful experience in managing a chylous reflux: importance of lymphoscintigraphy. Clin Nucl Med. 2014 May;39(5):485-7.
- Padma S, Sundaram PS, Babu KS. Unsuspected chylous ascites in an asymptomatic case of Rosai Dorfman disease. Clin Nucl Med. 2013 May;38(5):367-71.
- Atkinson C, Banks K. Imaging Idiopathic Chylopericardium With 99mTc-SC Lymphoscintigraphy and SPECT/CT. Clin Nucl Med. 2015 Nov;40(11):e508-10
- Peña Quián YI, Hernández Ramirez P, Batista Cuellar JF, Perera Pintado A, Coca Pérez MA. Lymphoscintigraphy for the assessment of autologous stem cell implantation in chronic lymphedema. Clin Nucl Med. 2015 Mar;40(3):217-9.