

Iran J Nucl Med. 2024;32(1):88-91 [Serial No. 62]

Homepage: https://irjnm.tums.ac.ir/

A 10 years old girl with complain of hematuria and recurrent febrile urinary tract

infection (UTI), with a history of bilateral vesicoureteric reflux (VUR) leading to

nephrectomy as a result of a non-functional left kidney 3 yrs previously , was

referred to our department for diuretic renal scan. The study showed normal

function of the right kidney, normal excretion of the tracer from pyelocalyceal

(PC) system, along with a small ibsilateral cortical defect. No active renal tissue was noted on the left side. Post void images showed a collection of activity on the left side of the bladder. The SPECT/CT also demonstrated this collection of

activity on the same region compatible with post nephrectomy distal ureteral

stump. Our case study revealed the diuretic renal scan can be of help in detection

of ureterocele in post nephrectomy remained distal ureteral stump which might

present with symptoms such as pain and hematuria. In addition our case

underscores the importance of SPECT/CT for reaching a correct diagnosis in these

CASE REPORT

Detection of ureterocele in distal ureteric stump following nephrectomy on diuretic renal scan and SPECT/CT

Mitra Ghahraman, Pegah Sahafi, Azadeh Sahebkari, Hadi Samadi, Ramin Sadeghi

Nuclear Medicine Research Center, Mashhad University of Medical Sciences, Mashhad, Iran

ABSTRACT

patients.

ARTICLE INFO

Article History: Received: 29 April 2023 Revised: 19 November 2023 Accepted: 20 November 2023 Published Online: 19 December 2023

Keyword: Diuretic renal scan [^{99m}Tc]Tc-EC Ureteric stump Nephrectomy Delayed imaging

*Corresponding Author: Dr. Ramin Sadeghi Address: Nuclear Medicine Research Center, Mashhad University of Medical Sciences, Mashhad, Iran Email: sadeghir@mums.ac.ir



How to cite this article: Ghahraman M, Sahafi P, Sahebkari A, Samadi H, Sadeghi R. Detection of ureterocele in distal ureteric stump following nephrectomy on diuretic renal scan and SPECT/CT. Iran J Nucl Med. 2024;32(1):88-91.

https://doi.org/10.22034/IRJNM.2023.129254.1558

Copyright © 2024 The Authors. Published by Tehran University of Medical Sciences.

This work is published as an open access article distributed under the terms of the Creative Commons Attribution 4.0 License (http://creativecommons.org/licenses/by-nc/4). Non-commercial uses of the work are permitted, provided the original work is properly cited.

INTRODUCTION

Diuretic renography is a non-invasive, imaging modality with ability to evaluate renal function and urinary drainage in a single procedure. Tracer accumulation in unusual areas can be a problematic clinical scenario during diuretic renal scan [1, 2]. SPECT/CT hybrid imaging are increasingly performed in nuclear medicine departments, but it's not routinely applied in diuretic renal scintigraphy, although as in our case can have a very helpful role.

CASE PRESENTATION

A 10 years old girl with complain of hematuria, with a history of open nephrectomy 3 years ago for a non-functional left kidney was referred to our department for diuretic renal scan. Before surgery, she had recurrent febrile urinary tract infection (UTI) with bilateral vesicoureteric reflux (VUR). In the current admission, ultrasonography showed a focus of urine collection postero-lateral to bladder. The imaging was performed using 92.5 MBq (2.5 mCi) [99mTc]Tc-EC augmented by furosemide injection. The scan revealed normal perfusion and function of the right kidney with normal excretion of the tracer from PC system except for a small lateral border cortical defect. No active renal tissue was noted on the left side. Delayed post void images showed a collection of activity on the left side of the bladder (Figure 1). SPECT/CT of the abdominopelvic area showed a collection of activity on the left side of the bladder compatible with post nephrectomy remained distal ureteral stump [3, 4] (Figure 2). Cortical defect of the right kidney was also better visualized on the SPECT/CT images (Figure 3). The patient underwent distal ureterectomy with resolution of hematuria.



Figure 1. Normal function and excretion of the tracer from pyelocalyceal (PC) system of the right kidney were detected in the dynamic phase of duretic renal scan. Also small cortical defect was noted in the lateral border of this kidney (arrow). No active renal tissue was noted on the left side. Post void images showed a collection of activity on the left side of the bladder (open arrow)

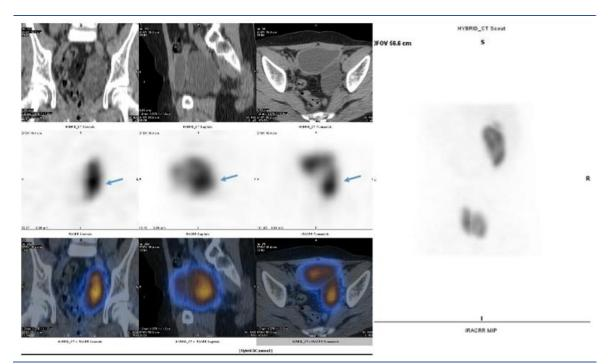

Figure 2. SPECT/CT of the abdominopelvic area showed a collection of activity on the left side of the bladder compatible with remained distal ureteric stump (arrows)

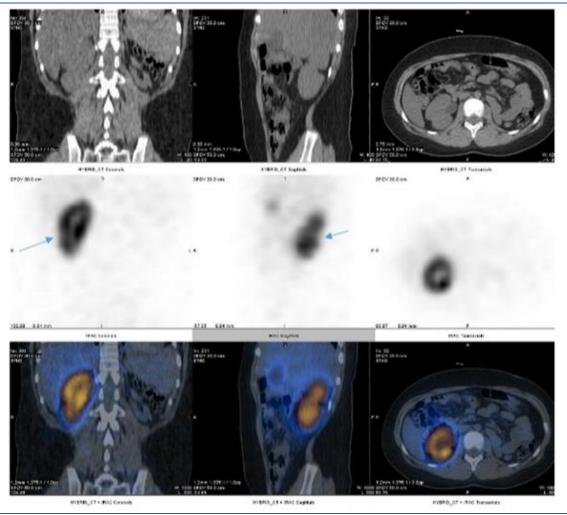

Figure 3. Cortical defect of the right kidney was also better visualized on the SPECT/CT images (arrows)

DISCUSSION

Ureteral stumps left after nephrectomy for primary vesicoureteroreflux, usually demonstrate a low complication rate and most patients remain asymptomatic. However recurrent bacteriurea, hematuria, urolithiasis and malignancy have all been reported. Due to low incidence of complications associated with a refluxing ureteral stump, nephrectomy and proximal ureterectomy has been recommended as the procedure of choice for treatment of reflux into a non-functioning kidney. In addition if an asymptomatic ureteral remnant is present, then distal ureterectomy decreases the rate of symptomatic UTIs in patients, whom suffered from recurrent episodes of haematuria and bacteriurea despite being on antibiotic treatment [5-7]. Several imaging methods including intravenous pyelography, voiding cystoureterography, have all been used for evaluation of ureteral stump syndrome. Diuretic renal scan can also be of help in this clinical scenario. Our case also underscores the importance of SPECT/CT for reaching a correct diagnosis [8-10].

CONCLUSION

Our case study demonstrated diuretic renal scan can be of help in detection of ureterocele in remained post nephrectomy distal ureteral stump in patients returning with symptoms such as hematuria. In addition our case underscores the importance of SPECT/CT for reaching a correct diagnosis in these patients.

REFRENCES

- Taylor AT, Brandon DC, de Palma D, Blaufox MD, Durand E, Erbas B, Grant SF, Hilson AJW, Morsing A. SNMMI Procedure Standard/EANM Practice Guideline for Diuretic Renal Scintigraphy in Adults With Suspected Upper Urinary Tract Obstruction 1.0. Semin Nucl Med. 2018 Jul;48(4):377-90.
- Shariati F, Dabbagh Kakhki VR, Sadeghi R. Urinary reflux to the non-functioning previous renal graft. Iran J Nucl Med. 2012;20(2):41-43.
- Arora S, Yadav P, Ansari MS. Diagnosis and management of symptomatic residual ureteral stump after nephrectomy. BMJ Case Rep. 2015 Feb 26;2015:bcr2015209441.
- Androulakakis PA, Stephanidis A, Antoniou A, Christophoridis C. Outcome of the distal ureteric stump after (hemi)nephrectomy and subtotal ureterectomy for reflux or obstruction. BJU Int. 2001 Oct;88(6):586-9.
- Biswas K, Singh AG, Ganpule AP, Sabnis RB, Desai MR. Clinical features and management of ureteric stump syndrome: Single-centre experience and contemporary literature review. Asian J Urol. 2022 Apr;9(2):193-6.
- Taylor AT. Radionuclides in nephrourology, part 1: Radiopharmaceuticals, quality control, and quantitative indices. J Nucl Med. 2014 Apr;55(4):608-15.
- Katsui M, Iwasawa T, Kitaoka S, Hideki O, Hattori S, Hara S. Pure laparoscopic total ureterectomy for urothelial carcinoma that occurred in the ureteral stump after nephrectomy: A case report. Urol Case Rep. 2021 Feb 26;37:101618.
- Narayana C, Tripathi M, Kumar A, Gowda NK, Phom H, Chandra P, Bandopadhyaya G, Bal C. Technetium-99m-L,Lethylenedicysteine renal scan as a single-modality investigation for the evaluation of renal morphology and function: a comparative study with technetium-99mdimercaptosuccinic acid. Nucl Med Commun. 2004 Jul;25(7):743-7.
- Lin CC, Shih BF, Shih SL, Tsai JD. Potential Role of Tc-99m DTPA Diuretic Renal Scan in the Diagnosis of Calyceal Diverticulum in Children. Medicine (Baltimore). 2015 Jun;94(24):e985.
- Shubha AM, Das K. Retaining the refluxing lower ureteral stump of a non-functioning kidney to preserve contralateral renal function. J Pediatr Urol. 2015 Jun;11(3):150.e1-6.