Comparison between early and delayed images of ⁶⁷Ga scintigraphy for evaluation of recurrent lymphoma

Toktam Mohammadi Rana¹, Mohammad Mahdi Koushyar², Abbas Shirdel², Vahid Reza Dabbagh kakhki¹, Mehdi Momennezhad¹, Seyed Rasoul Zakavi¹, Kamran Aryana¹, Hosnoddin Nabiev¹, Ramin Sadeghi¹

¹Nuclear Medicine Research Center, Faculty of Medicine, Imam Reza Hospital, Mashhad University of Medical Sciences, Mashhad, Iran
²Hematology Department, Faculty of Medicine, Mashhad University of Medical Sciences, Mashhad, Iran

(Received 18 November 2011, Revised 6 December 2011, Accepted 14 December 2011)

ABSTRACT

Introduction: Despite widespread use of ⁶⁷Gallium for lymphoma evaluation, timing of imaging after injection is a matter of controversy and to the extent of our knowledge no direct comparison has been made between early and delayed gallium images. We aimed to compare 24 and 48 hours post injection planar gallium imaging for evaluation of lymphoma recurrence.

Methods: 255 patients suspicious of recurrent lymphoma were included in the study. Twenty four and 48 hours post injection (10 mCi) whole body Gallium imaging was performed. Semi-quantitative evaluation (background corrected) was carried out in positive whole body ⁶⁷Gallium scans. Diagnosis of recurrence was made by combination of clinical or pathologic examination if possible. In 59 patients the final diagnosis was made by tissue biopsy. In case of uncertain diagnosis, follow up of the patients (mean duration of 13 months) was used. The diagnosis was finally made by the referring hematologist.

Results: Whole body gallium scintigraphy was positive in 115 out of 150 patients with recurrence (sensitivity of 76%). Comparison of the 24 and 48 hour images did not show any new lesion in the 48 hour images. However, delayed 48 hours images were required for definite detection of the gallium avid lesions in the abdominal and pelvic areas in 40 patients. Semi-quantitative evaluation of the lesions showed higher lesion to background ratio for 48 compared to the 24 hour images (p<0.001).

Conclusions: Considering higher lesion to background activity in the 48 hour images, delayed whole body ⁶⁷Gallium imaging may be more desirable for diagnosis of recurrent lymphoma, however 24 hour images may be sufficient. Delayed imaging can be reserved for suspicious activities (such as in abdominal images). This strategy can save time and is more convenient for the imaging centers.

Keywords: ⁶⁷Gallium, SPECT, Planar imaging, Lymphoma, Time of Imaging

Iran J Nucl Med 2011;19(2):13-19

Corresponding author: Dr Ramin Sadeghi, Nuclear Medicine Research Center, Imam Reza Hospital, Mashhad University of Medical Sciences, Ebn Sina Street, Mashhad, Iran. E-mail: sadeghir@mums.ac.ir

INTRODUCTION

One of the most common hematopoietic system malignancies is lymphoma, which is distinguished by lymphadenopathy in various parts of the body (1, 2).

Although cross-sectional studies such as CT scanning are in increasing use for management of lymphoma, these procedures are not adequate enough to evaluate recurrence or disease resistance after treatment (3).

A shortcoming of anatomical imaging such as CT scan is difficulty in differentiating between residual tumor masses and nonviable necrotic tissues (4, 5).

Nuclear medicine procedures play an important role in these situations including FDG-PET, ⁶⁷Ga, etc (6, 7).

Gallium is a tumor-imaging agent which presents important prognostic and diagnostic information regarding lymphoma (8-10). Its uptake is an indicator of the presence of viable lymphoma tissue while in fibrotic and necrotic tissue gallium scan is negative (11). In addition, gallium scan has a high sensitivity and specificity in order to diagnose the early recurrence of lymphoma (12-14). SPECT scanning is routinely used and significant evidence illustrates that SPECT method improves the sensitivity and specificity of ⁶⁷Gallium imaging not only before but also after treatment (3).

Timing of imaging after injection is a matter of controversy. Although guidelines and several studies recommend delayed imaging (after 48 hours) for better detection of ⁶⁷Gallium avid lesions (with increasing target to background ratio), to the extent of our knowledge no direct comparison has been made between early and delayed gallium imaging (10, 15-19).

In the current study, we compared 24 and 48 hours post injection planar gallium imaging in patients referred to our department for evaluation of lymphoma recurrence.

METHODS

255 patients referred to our department for evaluation of suspicious recurrent ⁶⁷Gallium scintigraphy lymphoma with (from April 2004 to January 2009) were included in the study. Intravenous Gallium-67 was used for all patients with the dose of 10 mCi. Twenty four and 48 hours post injection whole body imaging was performed for the patients using dual head variable angle gamma camera (E.CAM Siemens). All patients used mild laxative (Milk of Magnesia (MOM)) during the acquisition days. In case of any suspicious activity (for example in the abdomen), complementary projections as well as delayed imaging were done. Four ⁶⁷Gallium photopeaks with 20% window (93, 184, 300, and 393 KeV) were used and the camera was equipped with a medium energy collimator. Whole body scanning was performed at the speed of 10 cm/min. Two nuclear medicine physicians reviewed the images independently in retrospect. Twenty four and 48 hour whole body image sets were evaluated regarding any activity outside the normal distribution of the ⁶⁷Gallium in the body. In case of any disagreement, the third nuclear medicine specialist opinion was requested. Semievaluation quantitative (background corrected) was also performed in positive whole body ⁶⁷Gallium scans by placing ROIs on the active lesions as well as on the thigh soft tissue on both sets of 24 and 48 hour images. Lesion to background ratio was calculated as (total counts of lesion ROI-total count of a same size thigh ROI) divided by total count of a same sized thigh ROI.

Diagnosis of recurrence was made by combination of clinical (palpable lymph nodes, presence of symptoms such as fever, night sweating, anorexia, or weight loss, elevated liver function tests and Erythrocyte Sedimentation Rate (ESR)) and imaging

findings (chest X-Ray, CT scan, ultrasound examination) or pathologic examination if possible (2). In 59 patients the final diagnosis was made by tissue biopsy. Any new lymphadenopathy in the CT scan in the proper clinical setting was considered as recurrence. In case of uncertain diagnosis, follow up of the patients (mean duration of 13 months) was used. The diagnosis was finally made by the referring hematologist.

Data were analysed by SPSS version 11.5. Continuous variables were shown as mean \pm standard deviation (SD). Paired t-test was used for comparison of means between 24 and 48 hour images. P=0.05 was set as the threshold of statistical significance.

RESULTS

Baseline characteristics of the patients are shown in Table 1. The age range of the patients was 11-60 years.

Lymphoma recurrence was the final diagnosis in 150 patients. The anatomical location of the recurrence and ⁶⁷Gallium positivity rate for each location is presented in Table 2.

 Table 1. Baseline characteristics of the patients.

For supra-diaphragmatic and infradiaphragmatic lymphadenopathies the sensitivity of scintigraphy was 77.5% (131/169) and 66.6% (12/18) respectively.

The whole body ⁶⁷Gallium scintigraphy was positive in 115 out of 150 patients with recurrence (sensitivity of 76% ([70%-83%] 95% confidence intervals)). with Comparison of the 24 and 48 hour image sets did not show any new lesion on the 48 hour images. However, delayed 48 hours images were required for definite detection of the 67Gallium avid lesions in the abdominal and pelvic areas in 40 patients. Semi-quantitative evaluation of the lesions showed the mean lesion to background ratio of 2.3±1.1 and 3.1±0.9 for 24 and 48 hour images respectively (p<0.001) (Figure 1).

DISCUSSION

It is shown that early detection of lymphoma can increase the chance of long-term survival of the patients (10). The superior imaging modality for lymphoma imaging is ¹⁸F-FDG PET (20), but procedures such as ⁶⁷Gallium study are still in use in those centers not equipped with PET facility.

		Number of patients with recurrence	Number of patients with positive ⁶⁷ Ga-Scan	P value
Age	24.3±14 years	N/A	N/A	N/A
Gender				>0.05
Female	115	76	58	
Male	140	74	57	
Lymphoma Type				>0.05
Hodgkin's	101	65	50	
Non-Hodgkin's	149	85	65	
Indolent	5	1	1	
Aggressive	144	84	64	

Early detection of lymphoma can be achieved by several methods such as routine clinical examination, and lab or imaging findings. Several studies showed that ⁶⁷Gallium scintigraphy especially with the SPECT method can detect lymphoma recurrence more efficiently than the other methods (such as clinical examination and CT scanning) (12, 13, 21-24).

Table 2. Rate of ⁶⁷Gallium positivity for differentanatomical locations of recurrence.

Site	Number of patients	Patients with positive scintigraphy	
Lymphadenopathy			
Neck	27	26(96.2%)	
Supraclavicular	7	7(100%)	
Axillary	10	7(70%)	
Intra-thoracic	125	101(80.8%)	
Retro-preitoneal	12	7(58.3%)	
Inguinal-pelvic	6	5(83.3%)	
Visceral			
Liver	3	3(100%)	
Lung	9	7(77.7%)	
Spleen	9	6(66.6%)	
Bone	2	1(50%)	

Our study showed 76% overall sensitivity for detection of lymphoma recurrence which is in accordance to the other studies (3). Different genders and types of lymphoma (Hodgkin's and NHL) did not show any statistically significant difference regarding sensitivity for recurrence detection. This is also in accordance to other studies (24-27). Although it is reported that sensitivity of ⁶⁷Gallium scintigraphy dependents on the histological sub-type of the lymphoma with higher sensitivity in aggressive types, in our study the number of patients with indolent lymphoma was not high enough to make any conclusion in this regard (28).

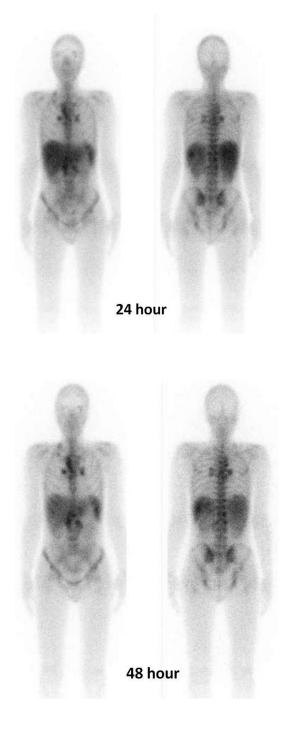

Figure 1. 24 and 48 hour whole body ⁶⁷Gallium images of a patient with recurrent lymphoma. Note higher lesion to background activity of the 48 hour images in the thoracic as well as abdominal lesions.

The anatomical location of lymphoma lesions also affects the sensitivity of ⁶⁷Gallium scintigraphy for diagnosis. It is reported that supra-diaphragmatic lesions are more likely to be detected by ⁶⁷Gallium imaging compared to the sub-diaphragmatic involvement (18, 29, 30). This was also true in our study. For supra-diaphragmatic and infra-diaphragmatic lymphadenopathies the sensitivity of scintigraphy was 77.5% (131/169) and 66.6% (12/18) respectively. It is also shown that sensitivity of lesion detection was higher in neck and compared mediastinum to the retroperitoneal region or axilla (29). Our study also showed the same finding (sensitivity of 96.2% and 80.8% for neck and mediastinal lymph nodes and 70% and 58.3% for axillary and retroperitoneal lymph nodes). The lower sensitivity for the lesions in the sub-diaphragmatic area is most likely due to interfering activity of the ⁶⁷Gallium in the abdomen specially colon (29). It is worth mentioning that our study suffered from low sample size in the axillary and retroperitoneal lymph nodes likely affecting the results.

⁶⁷Gallium has been used for imaging different tumors since approximately 25 years ago (15) for staging (30), detecting progression or relapse (12), predicting of outcome (26) and response to therapy (18). The physical half-life of gallium-67 is 78 hours and during the first 24 hours after injection about 10-15% of injected dose of gallium is excreted by kidneys. After this time gastrointestinal tract is the principal way of excretion. This is the main reason that imaging of abdominal tumors can be problematic in some patients. 48 hours after injection, almost 75% of injected gallium remains in the patient's body and is distributed among different body organs such as soft tissues, bone, bone marrow and liver (16). Generally, initial images are obtained 18-72 hours post injection. Delayed images at 96 hours or later (5-10 days after injection) may be necessary for

clearance of nonspecific body activities and also in abdomen imaging (routine renal and colonic activity can alter scintigraphies of abdomen). Early images, at 4-6 hours post injection, are also helpful in acute inflammation in order to omit extensive bowel activity (15, 19).

Despite the recommendation of delayed imaging in the tumor imaging with ⁶⁷Gallium, direct comparison between early and delayed images has not been studied before (17, 18). In the present study 48 hour whole body scintigraphy did not show any new lesion which was not apparent on the early images. However, semi-quantitative evaluation showed statistically significant increase in lesion to background ratio on the 48 hour images compared to the 24 hour image sets. This is due to clearance of the radiotracer from the interstitial tissues and can help to detect abnormal gallium avid lesions more easily (16).

Another aspect of ⁶⁷Gallium scintigraphy is imaging of the abdominal lesions. As mentioned above, ⁶⁷Gallium is excreted through kidneys and colon and this can cause problem in differentiation of abnormal Gallium-avid lesions from physiological activity in the colon or urinary tract. Delayed imaging is very helpful in this situation. Abnormal activity would not move as the time passes despite movement of the excreted tracer in the colon (15, 19). Our study also showed the same finding. Delayed imaging was necessary for definite differentiation of the excreted tracer in the colon from Gallium avid lesions in the abdomen in 40 patients.

CONCLUSION

Considering higher lesion to background activity in the 48 hour images, delayed whole body ⁶⁷Gallium imaging may be more desirable for diagnosis of lymphoma recurrence, however 24 hour images would could be sufficient and delayed imaging can

be reserved for suspicious activities (such as abdominal uptakes). This strategy can save time and more convenient for the patients.

Acknowledgement

This study was supported by a grant from the vice-chancellor of research of Mashhad University of Medical Sciences and is the result of a thesis under the approval number of 87554.

REFERENCES

- 1. Horvat M, Novakovic BJ. Effect of response quality and line of treatment with rituximab on overall and disease-free survival of patients with B-cell lymphoma. Radiol Oncol 2010;44(4):232-8.
- 2. Gospodarowicz MK. Hodgkin's lymphoma-patient's assessment and staging. Cancer J. 2009;15(2):138-42.
- **3.** Front D, Israel O, Epelbaum R, Ben Haim S, Sapir EE, Jerushalmi J et al. Ga-67 SPECT before and after treatment of lymphoma. Radiology. 1990;175(2):515-9.
- 4. Hagemeister FB, Purugganan R, Podoloff DA, Hess M, Rodriguez MA, McLaughlin P et al. The gallium scan predicts relapse in patients with Hodgkin's disease treated with combined modality therapy. Ann Oncol. 1994;5 Suppl 2:59-63.
- Israel O, Front D, Epelbaum R, Ben-Haim S, Jerushalmi J, Kleinhaus U et al. Residual mass and negative gallium scintigraphy in treated lymphoma. J Nucl Med. 1990;31(3):365-8.
- 6. Divgi C. Imaging: staging and evaluation of lymphoma using nuclear medicine. Semin Oncol. 2005;32(1 Suppl 1):S11-8.
- Kostakoglu L, Goldsmith SJ. Lymphoma imaging: nuclear medicine. Cancer Treat Res. 2006;131:363-412.
- 8. Morton KA, Jarboe J, Burke EM. Gallium-67 imaging in lymphoma: tricks of the trade. J Nucl Med Technol. 2000;28(4):221-32.
- Edwards CL, Hayes RL. Tumour scanning with ⁶⁷Ga-citrate. J Nucl Med 1969;10:103-5.
- **10.** Even-Sapir E, Israel O. Gallium-67 scintigraphy: a cornerstone in functional

imaging of lymphoma. Eur J Nucl Med Mol Imaging. 2003 Jun;30 Suppl 1:S65-81.

- **11.** Iosilevsky G, Front D, Bettman L, Hardoff R, Ben-Arieh Y. Uptake of gallium-67 citrate and [2-3H]deoxyglucose in the tumor model, following chemotherapy and radiotherapy. J Nucl Med. 1985;26(3):278-82.
- Front D, Bar-Shalom R, Epelbaum R, Haim N, Ben-Arush MW, Ben-Shahar M et al. Early detection of lymphoma recurrence with gallium-67 scintigraphy. J Nucl Med. 1993;34(12):2101-4.
- **13.** Weeks JC, Yeap BY, Canellos GP, Shipp MA. Value of follow-up procedures in patients with large-cell lymphoma who achieve a complete remission. J Clin Oncol. 1991;9(7):1196-203.
- Zinzani PL, Magagnoli M, Franchi R, Zompatori M, Frezza G, Galassi R et al. Diagnostic role of gallium scanning in the management of lymphoma with mediastinal involvement. Haematologica. 1999;84(7):604-7.
- **15.** Bartold SP, Donohoe KJ, Fletcher JW, Haynie TP, Henkin RE, Silberstein EB et al. Procedure guideline for gallium scintigraphy in the evaluation of malignant disease. Society of Nuclear Medicine. J Nucl Med. 1997;38(6):990-4.
- **16.** Bombardieri E, Aktolun C, Baum RP, Bishof-Delaloye A, Buscombe J, Chatal JF et al. ⁶⁷Ga scintigraphy: procedure guidelines for tumour imaging. Eur J Nucl Med Mol Imaging. 2003 Dec;30(12):BP125-31.
- Front D, Bar-Shalom R, Mor M, Haim N, Epelbaum R, Frenkel A et al. Hodgkin disease: prediction of outcome with 67Ga scintigraphy after one cycle of chemotherapy. Radiology. 1999;210(2):487-91.
- Front D, Israel O. The role of Ga-67 scintigraphy in evaluating the results of therapy of lymphoma patients. Semin Nucl Med. 1995;25(1):60-71.
- Seabold JE, Palestro CJ, Brown ML, Datz FL, Forstrom LA, Greenspan BS et al. Procedure guideline for gallium scintigraphy in inflammation. Society of Nuclear Medicine. J Nucl Med. 1997;38(6):994-7.
- **20.** Huić D, Mutvar A, Kinda-Bašić S, Aurer I, Ciglar M, Grošev D et al. Negative predictive value of F-18-FDG coincidence

PET in patients with Hodgkin's disease and a residual mass after therapy: a retrospective diagnostic test study. Radiol Oncol 2009;43(4):258-263.

- **21.** Front D, Bar-Shalom R, Mor M, Haim N, Epelbaum R, Frenkel A et al. Aggressive non-Hodgkin lymphoma: early prediction of outcome with 67Ga scintigraphy. Radiology. 2000;214(1):253-7.
- 22. Harisankar CN, Kamaleshwaran KK, Bhattacharya A, Singh B, Mittal BR. Negative predictive value of gallium-67 SPET/CT in a case of Hodgkin's lymphoma with bulky mediastinal disease. Hell J Nucl Med. 2009;12(1):64-5.
- 23. Malamitsi J, Kosmidis H, Valotassiou B, Bonou I, Andreou J. Negative gallium-67 citrate and positive positron emission tomography/computed tomography spleen scans, in Hodgkin's stage IV lymphoma. Hell J Nucl Med. 2007;10(2):116-8.
- 24. Sadeghi R, Nabiev H, Dabbagh Kakhki VR, Momennejad M, Mohammadi Rana T, Zakavi SR et al. Sensitivity of gallium scintigraphy for evaluation of recurrent lymphoma: comparison of planar and SPECT imaging. Iran J Nucl Med 2010;18(1):45-51.
- 25. Alvarez Ruiz S, Rodeño Ortiz De Zárate E, Alonso Colmenares I, Cortés Hernández J, Alcorta P. Effectiveness of (67)Ga scintigraphy in the diagnosis of lymphoma relapse. Rev Esp Med Nucl. 2002;21(2):88-92.

- **26.** Delcambre C, Reman O, Henry-Amar M, Peny AM, Macro M, Cheze S et al. Clinical relevance of gallium-67 scintigraphy in lymphoma before and after therapy. Eur J Nucl Med. 2000;27(2):176-84.
- 27. Tumeh SS, Rosenthal DS, Kaplan WD, English RJ, Holman BL. Lymphoma: evaluation with Ga-67 SPECT. Radiology. 1987;164(1):111-4.
- 28. Tsukamoto N, Kojima M, Hasegawa M, Oriuchi N, Matsushima T, Yokohama A et al. The usefulness of (18)Ffluorodeoxyglucose positron emission ((18)F-FDG-PET) tomography and а comparison of (18)F-FDG-PET with (67)gallium scintigraphy in the evaluation of lymphoma: relation to histologic subtypes based on the World Health Organization classification. Cancer. 2007;110(3):652-9.
- **29.** Castellani MR, Cefalo G, Terenziani M, Aliberti G, Maccauro M, Alessi A et al. Gallium scan in adolescents and children with Hodgkin's disease (HD). Treatment response assessment and prognostic value. Q J Nucl Med. 2003;47(1):22-30.
- 30. Seabold JE, Votaw ML, Keyes JW Jr, Foley WD, Balachandran S, Gill SP. Gallium citrate Ga 67 scanning: clinical usefulness in lymphoma patients. Arch Intern Med. 1976;136(12):1370-4.