Atypical non-[99mTc]Tc-MIBI avid parathyroid adenoma with a sternal brown tumor, mimicking ectopic parathyroid adenoma in planar and SPECT images: Importance of SPECT/CT acquisition

Hessamoddin Roustaei¹, Mohammad Ali Yaghoubi², Zahra Bakhshi Golestani¹, Ali Sadrizadeh³, Ramin Sadeghi¹, Somayeh Barashki¹, Atena Aghaee¹

¹Nuclear Medicine Research Center, Mashhad University of Medical Sciences, Mashhad, Iran ²Metabolic Syndrome Research Center, School of Medicine, Mashhad University of Medical Sciences, Mashhad, Iran

³Cardiothoracic Surgery and Transplant Research Center, Imam Reza Hospital, Faculty of Medicine, Mashhad University of Medical Sciences, Mashhad, Iran

(Received 20 April 2021, Revised 10 October 2021, Accepted 19 October 2021)

ABSTRACT

Primary hyperparathyroidism (pHPT) is defined by the excess level of parathyroid hormone (PTH). Parathyroid adenoma is responsible for about 80% of all pHPT. Parathyroid adenoma with cystic feature and atypical pathology is recognized as a rare entity. Technetium-99m methoxy isobutyl isonitrile ([99mTc]Tc-MIBI) scintigraphy has favorable detection rate for ectopic gland as well as the brown tumors. SPECT/CT plays critical role in localizing abnormal tracer uptake. Herein, we report a severely hypercalcemic patient with cystic atypical parathyroid adenoma and mediastinal uptake, which was confined to a sternal lytic lesion (suggestive of brown tumor), which highlights the importance of SPECT/CT in [99mTc]Tc-MIBI imaging.

Key words: Atypical parathyroid adenoma; Brown tumor; SPECT/CT; Technetium-99m; MIBI

Iran J Nucl Med 2022;30(1):76-79 Published: January, 2022 http://irjnm.tums.ac.ir

Corresponding author: Dr Atena Aghaee, Nuclear Medicine Research Center, Mashhad University of Medical Sciences, Mashhad, Iran. E-mail: aghaeeat@mums.ac.ir

INTRODUCTION

Hyperparathyroidism is a relatively common medical condition and the patient can be asymptomatic for a long time [1, 2]. Primary hyperparathyroidism (pHPT) is defined by the excess level of parathyroid hormone (PTH) due to adenomatous, hyperplastic parathyroid tissue and rarely parathyroid adenocarcinoma [3]. Isolated parathyroid adenoma is responsible for about 80% of all pHPT cases [3, 4].

Atypical (solid and cystic) adenoma and adenocarcinoma is considered as a very uncommon aetiology of pHPT [4]. Parathyroid adenoma with cystic feature and atypical pathology is recognized as a rare presentation [5, 6].

Among various imaging tools for pre-operative evaluation of parathyroid adenoma, [99mTc]Tc-MIBI and ultrasonography (US) are indicated as modalities of choice [7]. [99mTc]Tc-MIBI scan has a very favorable detection rate for hyperfunctioning parathyroid tissues, ectopic gland and even brown tumors [8]. SPECT/CT acquisition plays a critical diagnostic role in discriminating and localizing abnormal tracer activity [9]. Herein, we report a patient presented with severe hypercalcemia, subsequently find to have a cystic atypical parathyroid adenoma along with mediastinal uptake, which was confined to a sternal lytic lesion (suggestive of brown which highlights the importance tumor), in [99mTc]Tc-MIBI imaging SPECT/CT localization of the parathyroid adenoma.

CASE PRESENTATION

A 39-year-old man with history of fatigue, mood swings and renal stone (Calcium Oxalate containing) in the past four years, presented with generalized musculoskeletal pain, polyuria and cognitive impairment with no other remarkable contributing personal or family history. Laboratory data revealed PTH level ranging from 866 to 1300 (pg/mL), calcium 14.5 (mg/dL), phosphorus level (2.2 mg/dL) and alkaline phosphatase 233 (IU/L). Additional lab data for evaluating MEN syndrome (e.g., prolactin, calcitonin and pheochromocytoma profile) were unremarkable. The patient was supposed to have thus BMD (Bone Mineral Density) measurement by DXA (dual-energy absorptiometry) was done and confirmed osteoporosis (lowest Z-score: -5.0). On physical examination, a thyroid nodule in the lower pole of the left thyroid lobe was palpated. Cervical ultrasound (US) showed cystic $(22 \times 16 \times 46)$ mm) with suspicious microcalcification adjacent to the lower pole of the left thyroid lobe extending to the thoracic inlet. In view of clinical assumption of parathyroid adenoma and since the patient was a candidate for minimally invasive surgery, a [99mTc]Tc-MIBI scan was performed for further evaluation. The scan findings in planar images

revealed an area of tracer uptake in the mediastinum, which was highly suspicious for an ectopic mediastinal parathyroid adenoma (Figure 1).

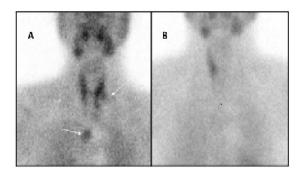

Fig 1. (A) Planar [^{99m}Tc]Tc-MIBI images depicted an area of tracer uptake in the mediastinum (solid arrow) with a focal zone of absent tracer activity in the lower pole of the left thyroid lobe (dotted arrow). (B) Six-month Follow-up scan showed no abnormal mediastinal uptake with evidence of left thyroid lobectomy.

In order to localize the exat location of the presumed ectopic parathyroid adenoma, SPECT/CT was performed from the cervico-thoracic region and a focal zone of absent tracer activity was noticed in the lower pole of the left thyroid lobe, which thought to be due to a [99mTc]Tc-MIBI cold thyroid nodule (Figure 2A). In addition, a focus of radiotracer uptake was surprisingly confined to a well-defined lytic lesion in the manubrium sterni (Figure 2B).

There was no other abnormal increased tracer activity throughout the neck and mediastinum in the SPECT/CT images. Due to severe hypercalcemia, the patient was admitted for proper management with calcitonin, IV infusion of normal saline hydration with addition of Pamidronate to achieve better treatment response. Considering patient history and paraclinical findings specially thyroid ultrasonography, the patient underwent left thyroid lobectomy by resection of cystic mass.

The pathology report was consistent with atypical parathyroid adenoma. After the lobectomy, calcium and PTH levels dropped to 8.5mg/dL and 160 pg/mL, respectively. After a six-month follow-up, he remained in continuous remission and the follow-up parathyroid scan (Figure 2C and 2D) revealed no uptake within the sternal lesion with evidence of osteoblastic reaction suggesting proper resolution of the assumed sternal brown tumor.

DISCUSSION

Parathyroid cysts are classified in two categories, functional and non-functional. Approximately 9% of parathyroid cysts entitled functional cystic adenoma [10]. Thus cystic parathyroid adenoma, particularly with atypical features, reflects a rare cause of pHPT [11].

Roustaei et al.

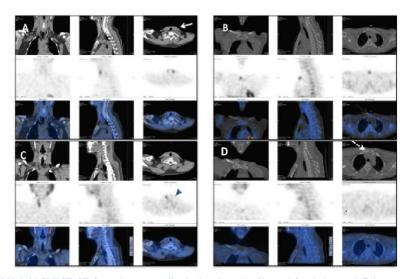

Fig 2. [99mTc]Tc-MIBI Hybrid SPECT/CT from thoraco-mediastinal region; (A) Showed focal photon-deficient area (white solid arrow) in the lower pole of the left thyroid lobe, (B) depicted a well-defined lytic lesion in the manubrium of sternum with uptake (colored solid arrow). (C, D) Six-month Follow-up [99mTc]Tc-MIBI scan revealed no uptake within the sternal lesion with evidence of osteoblastic reaction (arrow head, white dotted arrow).

The presumed pathogenesis of atypical cystic lesions in parathyroid is believed to be due to cystic degeneration of primary solid adenoma [12].

Although, pre-operative localization of parathyroid adenoma is still challenging and crucial to decrease surgical complications, a combination of SPECT/CT with planar [99mTc]Tc-MIBI scintigraphy can improve the accuracy of the scan [8, 13].

To the best of our knowledge, there are few cases of atypical cystic parathyroid adenoma with severe hypercalcemia and brown tumors in the literature.

This case highlights the importance of SPECT/CT acquisition. Performing SPECT/CT played a key role in the management of the patient. Since suspicious uptake in the planar images could be interpreted as an ectopic parathyroid gland in the mediastinum without further imaging, which is known as the most common place for ectopic parathyroid adenomas [14]. In our case, the activity in the mediastinal region localized to the brown tumor in the sternum, which was confirmed by application of SPECT/CT images, changed the surgical plan.

This case also illustrates the possibility of detecting cold parathyroid adenomas, which is not frequently encountered. Clinical and laboratory presentation of our patient made us to seek thoroughly for a responsible adenoma of the parathyroid gland and resulted in finding an atypical cystic parathyroid adenoma (despite being [99mTc]Tc-MIBI negative on the scan).

CONCLUSION

Technetium-99m methoxy isobutyl isonitrile ([99mTc]Tc-MIBI) scintigraphy has favorable detection rate for ectopic gland as well as the brown

tumors. SPECT/CT plays critical role in localizing abnormal tracer uptake.

REFERENCES

- Fard-Esfahani A, Aryana K, Eftekhari M, Vakili A, Saghari M. Localization of ectopic parathyroid adenoma with Tc-99m-MIBI. Iran J Nucl Med. 1998;6(1):11-7.
- Jangjou A, Forghani MN, Mehrabi BM, Dabagh Kakhki VR, Zakavi SR, Aryana K, Abdollahi A, Sadeghi R. Minimally invasive radio-guided surgery for hyperparathyroidism: an experience with Tc-99m Sestamibi. Iran J Nucl Med. 1998;17(1):12-7.
- Khang AR, Kim EK, Nam EY, Byeon SJ, Kim JH, Ohn JH, Hong ES, Choi HJ, Jung KC, Sung MW, Shin CS, Park KS, Kim SY. Primary hyperaparathyroidism due to cystic parathyroid adenoma not detected on 99mTc-sestamibi scan. Endocrinol Metab. 2012 3;27(1):83-8.
- Garg M, Kuhadiya N, Sandhu S, Mehta A, Batra M, Chaudhuri A. Atypical Cystic Parathyroid Adenoma Masquerading as a Thyroid Nodule and Presenting with Severe Hypercalcemia. Endocrinol Metab Int J. 2015;2(4):00028.
- Chen J, Ma Z, Yu J. Diagnostic pitfalls in a cystic ectopic intrathyroidal parathyroid adenoma mimicking a nodular goiter: A care-compliant case report. Medicine (Baltimore). 2019;98(5):e14351.
- Aliyev A, Ismayilov R, Musayev J, Yusifov S. Fine-needle aspiration washout in the diagnosis of cystic parathyroid adenoma. BMJ Case Reports. 2020;13(3):e234084.
- Li Q, Pan J, Luo Q, Wang Y, Bao Y, Jia W. The key role of 99mTc-MIBI SPECT/CT in the diagnosis of parathyroid adenoma: a case report. Arch Endocrinol Metab. 2015 Jun;59(3):265-9.
- Treglia G, Sadeghi R, Schalin-Jäntii C, Caldarella C, Ceriani L, Giovanella L. Detection rate of (99 m) Tc-MIBI SPECT/CT in the preoperative planning of patients with primary hyperparathyroidism: a meta-analysis. Head Neck. 2016;38(Suppl 1): E2159–E2172.

Roustaei et al.

- Stanciu M, Boicean LC, Popa FL. The role of combined techniques of scintigraphy and SPECT/CT in the diagnosis of primary hyperparathyroidism: A case report. Medicine (Baltimore). 2019 Jan;98(4):e14154.
- Hu Y, Cui M, Xia Y, Su Z, Zhang X, Liao Q, Jiang Y, Zhao Y. The clinical features of cystic parathyroid adenoma in chinese population: a single-center experience. Int J Endocrinol. 2018 Jul 15;2018:3745239.
- Monsour EP, Rifai F, Chacko J, Hamza A, Abusaada K. A rare case of severe hypercalcemia secondary to atypical parathyroid cystic adenoma with negative sestamibi scan. Cureus. 2020 Jan 31;12(1):e6830.
- McCoy KL, Yim JH, Zuckerbraun BS, Ogilvie JB, Peel RL, Carty SE. Cystic parathyroid lesions: functional and nonfunctional parathyroid cysts. Arch Surg. 2009 Jan;144(1):52-6; discussion 56.
- 13. McCoy KL, Ghodadra AG, Hiremath TG, Albarano A, Joyce JM, Yip L, Carty SE, Muthukrishnan A. Sestamibi SPECT/CT versus SPECT only for preoperative localization in primary hyperparathyroidism: a single institution 8-year analysis. Surgery. 2018 Mar;163(3):643-647.
- 14. Noussios G, Anagnostis P, Natsis K. Ectopic parathyroid glands and their anatomical, clinical and surgical implications. Exp Clin Endocrinol Diabetes. 2012 Nov;120(10):604-10.