

Iran J Nucl Med. 2023;31(2):185-188 [Serial No. 61]

Homepage: https://irjnm.tums.ac.ir/

ORIGINAL RESEARCH ARTICLE

Soft tissue uptake due to myoma on [99mTc]Tc-MDP bone scintigraphy: Report of a case

Maryam Abdinejad^{1,2}, Fariba Jafari^{1,2}, Mahdi Haghighatafshar^{1,2}

¹Department of Nuclear Medicine, School of Medicine, Shiraz University of Medical Sciences, Shiraz, Iran

²Nuclear Medicine and Molecular Imaging Research Center, Namazi Teaching Hospital, Shiraz University of Medical Sciences, Shiraz, Iran

ARTICLE INFO

Article History:

Received: 18 October 2022 Revised: 31 December 2022 Accepted: 07 January 2022 Published Online: 19 June 2023

Keyword:

Bone scintigraphy [^{99m}Tc]Tc-MDP Extraosseous uptake Soft tissue uptake SPECT/CT

ABSTRACT

A 43-year-old female known case of Systemic Lupus Erythematous was presented with chief complaints of pain and morning stiffness in her joints since 3 months ago. Her pain was intensified after Covid-19 pneumonia. She was referred to our nuclear medicine center to rule out active arthritis with three-phase bone scan. An interesting finding was abnormal large tracer accumulation in the pelvis, which was proved to be due to myoma.

*Corresponding Author: Dr. Mahdi Haghighatafshar Address: Nuclear Medicine and Molecular Imaging Research Center, Namazi Teaching Hospital, Shiraz University of Medical Sciences, Shiraz, Iran Email: afsharm@sums.ac.ir



How to cite this article: Abdinejad M, Jafari F, Haghighatafshar M. Soft tissue uptake due to myoma on [^{99m}Tc]Tc-MDP bone scintigraphy: Report of a case. Iran J Nucl Med. 2023;31(2):185-188.

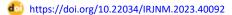

Copyright © 2023 The Authors. Published by Tehran University of Medical Sciences.

This work is published as an open access article distributed under the terms of the Creative Commons Attribution 4.0 License (http://creativecommons.org/licenses/by-nc/4). Non-commercial uses of the work are permitted, provided the original work is properly cited.

CASE PRESENTATION

A 43-year-old female known case of Systemic Lupus Erythematous was presented with chief complaints of pain and morning stiffness about 30 minutes duration in her joint more severe in small joints of both hands since 3 months ago. She expressed that her pain was intensified after Covid-19 pneumonia. In physical exam mild tenderness in her joints was detected. Laboratory assay were normal. The patient was referred to our nuclear medicine center to rule out active arthritis by 3-phase bone scintigraphy. Bone scintigraphy was performed by IV injection of 740 MBq (20 mCi) Tc-99m methylene diphosphonate ([99mTc]Tc-MDP) in 3 phases. As her utmost pain was in both hands, Angiographic phase was obtained from this region immediately after injection and followed by whole-body blood pool phase static images due to her polyarthralgia, 10 minutes later. Subsequently static delayed images were done after 3 hours and patient voiding.

While reviewing the study images, the scan revealed mild increased radiotracer uptake in both hands, elbows and shoulders, which were suggestive of joints arthritis. In whole-body blood pool and delayed planar images, a significant large round-shaped soft tissue activity with pressure effect on bladder in pelvic region was observed incidentally (Figures 1, 2 and 3).

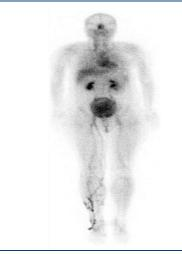

Fig 1. The 10-min delayed blood pool phase showed activity in a large round-shaped soft tissue mass with a pressure effect on the bladder in the pelvic region

After seeing this coincidence finding, we became curious and questioned the patient again. Except for recent abdominal enlargement, she did not mention any problems in the abdomen and pelvis.

For further evaluation, the patient underwent abdominopelvic sonography. The sonography showed that uterus was enlarged (about 13×9cm) associated with an ill defend heterogeneous slight hyperechoic solid mass measuring 11×7cm in the posterior aspect, causing pressure effect on the endometrium, in favor of myoma (Figure 4).

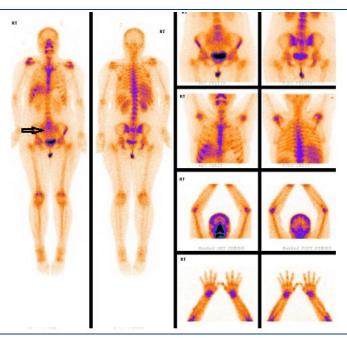

Fig 2. The 3h delayed images revealed mildly increased radiotracer uptake in both wrists, small joints of both hands, elbows, and shoulders, which was suggestive of mild inflammation. Mild haziness due to myoma was also noted in the pelvic cavity in anterior projection (arrow) which is easily distinguishable of bladder activity

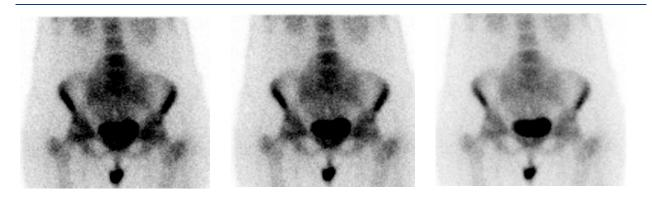

Fig 3. High-intensity anterior spot views of the pelvis show, huge round shape uptake above the bladder compatible with blood pool images and sonography findings. It is easily distinguishable from bladder uptake

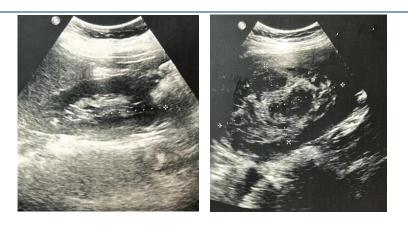

Fig 4. The sonography showed that Uterus was enlarged (about 13×9cm) associated with an ill defend heterogeneous slight hyperechoic solid mass measuring 11×7cm in the posterior aspect, causing pressure effect on the endometrium, in favor of myoma

DISCUSSION

A crucial imaging technique for the evaluation of metabolic problems in the skeletal system is bone scintigraphy [1-3]. The time interval between the administration of radiotracer and imaging is of great importance in the normal biodistribution of [99mTc]Tc-MDP. Several hours after the radiotracer has been administered, MDP is taken up by the genitourinary and skeletal systems. Immediately after IV injection, the flow or angiographic phase starts, during which the radiopharmaceutical's dispersion indicates the relative regional blood flow. After short period, the radiopharmaceutical а promptly enters the extracellular space. Thus, it is better to describe the blood pool phase as the soft tissue phase [4]. As [99mTc]Tc-MDP is distributed into the extracellular space, the binding of the radiotracer to hydroxyapatite crystals and calcium salts leads to the characteristic skeletal accumulation and uptake in other sites of calcium deposition throughout the body. The radiotracer unbounded to the skeleton will be excreted by the kidneys. To minimize the background uptake, imaging should be delayed until 2–3 h post-injection. As a result, in order to decline radiation exposure and enhance image quality, patients undergoing [^{99m}Tc]Tc-MDP bone scintigraphy are recommended to stay well hydrated.

After the detection of soft tissue uptake, the initial step is to rule out quality control-related technical causes including artifacts and pitfalls since they frequently result in undesirable distributions of radiotracer activity on bone scintigraphy. Due to the aluminum breakthrough of the molybdenum-technetium generator, colloidal contaminants during radiotracer production could have an impact on a variety of radionuclide studies. If there are no evident technical factors or artifacts, then extraosseous radioactivity might be due to an altered biodistribution. Underlying disorders are generally categorized into several origins according to their mechanisms, including

extraosseous calcifications (dystrophic or tissue injury), vascular problems, metabolic aspect (metabolic bone disease or malignant calcification), and malignancies. It should be considered that these mechanisms are often multifactorial [4]. The lack of additional lateral views, SPECT, or SPECT-CT is the limitation of this case report. This case report has been approved Ethics by the Committee (IR.SUMS.MED.REC.1401.471) and the Institutional Review Board of Shiraz University of Medical Sciences (No.27443) and informed consent forms were signed by the patient included in the study.

CONCLUSION

Paying attention to incidental findings in three phase bone scintigraphy and accurate reporting

of them may help better interpretation of the patient's symptoms.

REFERENCES

- Kim SH, Song BI, Won KS. Colon visualization on (99m)Tc-HDP whole-body bone scan due to sigmoid colon cancerrelated enterovesical fistula. Clin Nucl Med. 2015 Jan;40(1):68-9.
- Eftekhari M, Fard-Esfahani A, Haghighatafshar M, Keivan A, Beiki D, Aghahosseini F, Emami-Ardekani A, Saghari M. Bone scan with incidental visualization of the entire colon. Iran J Nucl Med. 2010;18(2):56-9.
- Hassan FU, Nathan M, Gnanasegaran G, Fogelman I. Soft tissue uptake in radionuclide bone scintigraphy. In: Fogelman I, Gnanasegaran G, van der Wall H, editors. Radionuclide and hybrid bone imaging. Berlin, Heidelberg: Springer; 2012.p.409-432.
- Wale DJ, Wong KK, Savas H, Kandathil A, Piert M, Brown RK. Extraosseous findings on bone scintigraphy using fusion SPECT/CT and correlative imaging. AJR Am J Roentgenol. 2015 Jul;205(1):160-72.