Lateral thyroid ectopia

Manjit Sarma, Borde Chaitanya Ravindra, Padma Subramanyam, Palaniswamy Shanmuga Sundaram, Karekkadan Sanjay Babu

Department of Nuclear Medicine & PET/CT, Amrita Institute of Medical Sciences, Cochin, Kerala, India

(Received 3 April 2012, Revised 27 June 2012, Accepted 22 July 2012)

ABSTRACT

We report here a rare case of lateral ectopia of thyroid without orthotopic thyroid tissue in an Indian teenager, who was referred to our department for a thyroid scintigraphy. Technetium Pertechnetate (99m TcO₄ $^-$) scan showed uptake in laterally placed soft tissue structure along with functioning thyroid tissue in high anterior midline neck region in line with thyroglossal tract. There is no uptake in the normal anatomical thyroid bed region. Ultrasound study of the neck confirmed a soft tissue structure on the right of midline appearing coarse in echotexture with internal vascularity and absent native thyroid gland. Ectopic thyroid tissue lateral to midline associated with thyroglossal tract remnant and absence of orthotopic thyroid tissue is known to be very rare.

Key words: Ectopic thyroid, Absent orthotopic thyroid tissue, Technetium pertechnetate scan.

Iran J Nucl Med 2012;20(1):42-44

Corresponding author: Dr Manjit Sarma, Department of Nuclear Medicine & PET/CT, Amrita Institute of Medical Sciences, Cochin-6802041, Kerala, India. E-mail: manjitsarma@aims.amrita.edu

INTRODUCTION

The incidence of ectopic thyroid gland is approximately 1 per 100,000 persons as per Mayo Clinic records [1]. Among all ectopic locations, laterally placed ectopic thyroid tissue with a normally located thyroid gland is reportedly a rare condition [2]. Even rarer is an ectopic thyroid lateral to midline with associated thyroglossal tract remnant and absent orthotopic thyroid tissue like the one being reported [3].

CASE REPORT

Our patient is a 17 years old, Indian male who presented with swelling in right lateral part of neck since 7 yrs with gradual increase in size. There is no family history of thyroid disease. He was referred to our department for a 99mTeO₄ thyroid scan to

evaluate the same. On physical examination, the neck swelling was 3x3 cm in size situated in right lateral aspect of the neck with movement on deglutition and protrusion of tongue. It was soft in consistency with ill-defined margins and visible lower border. ^{99m}TcO₄ SPECT/CT scan showed uptake to be corresponding to the laterally placed soft tissue structure right of midline and another focus of uptake to be corresponding to the midline anterior high cervical region in line with thyroglossal tract (Figs.1a, 1b and 3). There was no 99mTcO₄ uptake in the normal anatomical thyroid bed region .An USG neck done subsequently showed absence of native thyroid gland with a soft tissue structure measuring 38 x 15 x 11 mm in the right side of midline (Fig 2a) corresponding to the findings on ^{99m}T CO₄ scan (Fig 1a and 3). It appears coarse in echotexture with internal vascularity (Fig. 2b).

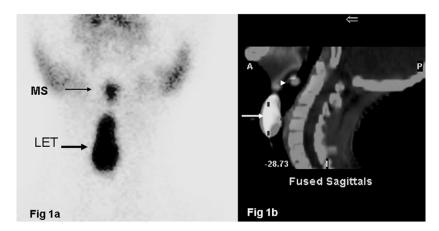

Fig 1a. ^{99m}Technetium Pertechnetate (^{99m}TcO₄⁻) thyroid scan showing tracer uptake in the laterally placed linear ectopic thyroid (LET) along with focal functioning thyroid tissue in lingual region (MS-midline swelling), also shows absence of thyroid gland in its normal anatomical site; **Fig 1b.** Sagittal SPECT CT images showing the uptake of ^{99m}Tc O₄⁻ corresponding to the laterally placed soft tissue (arrow) and focal functioning thyroid tissue in lingual region (arrow head). Non contrast CT (non-diagnostic localizing CT with tube current of 2 mA) image showing the hyperdense thyroid tissue (due to native iodine concentration in thyroid tissue) to be corresponding to the ^{99m}TcO₄⁻ uptake.

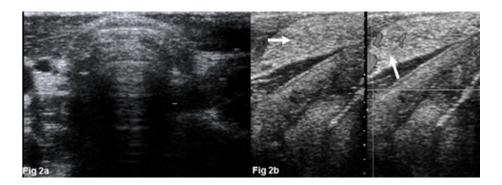

Fig 2a. USG neck showing absence of thyroid gland in the lower anterior neck; Fig 2b. USG neck showing a soft tissue structure measuring 38 x 15 x 11 mm on right of midline appearing coarse in echotexture with internal vascularity (arrow).

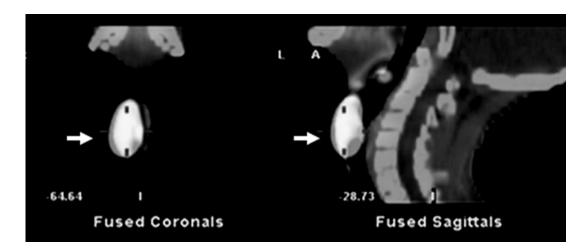

Fig 3. ^{99m}TcO₄ SPECT CT coronal and sagittal sections showing ^{99m}TcO₄ uptake in linear soft tissue on the right side of the midline (arrows).

DISCUSSION

Among all the congenital abnormalities, thyroid anomalies are known to be one of the most uncommon [4]. Possible sites of ectopic localization are along the course of thyroglossal duct or around the two lobes of the gland, anterior tongue, larynx, esophagus, mediastinum, diaphragm and, rarely, neck branchial cyst [1]. Ectopic thyroid tissues in trachea [5], heart [6] and gallbladder wall [7] have also been reported. Embryologically, the thyroid gland develops from 2 anlages: a large median endodermal anlage and two lateral anlages. The median anlage produces most of the thyroid parenchyma, while the lateral anlage is derived from the fourth pharyngeal pouch and contributes 1% to 30% of the thyroid weight [8]. In rare cases, failure of the lateral anlage to fuse with the median anlage can result in lateral ectopic thyroid gland. Commonly, failure in the descent of the median anlage results in a lingual thyroid gland [9]. Ectopic thyroid tissue found in the midline as also seen in our case is quite common. However, very rarely ectopic thyroid tissue in lateral part of neck is also seen [1, 10, 11]. This case is a unique combination of laterally placed ectopic thyroid with a midline ectopic thyroid tissue and absent native thyroid gland. However, a hypertrophied ectopic thyroid tissue from the median anlage along the course of the thyroglossal duct with some displacement to the right side is also a possibility and cannot be ruled out.

This case highlights that though ectopia of the thyroid gland is usually found along the course of the thyroglossal duct, we should be aware of the other possible sites of ectopia and also that although lateral ectopic thyroid gland with no orthotopic thyroid tissue is extremely rare, it may be encountered.

REFERENCES

- Neinas FW, Gorman CA, Devine KD, Woolner LB. Lingual thyroid. Clinical characteristics of 15 cases. Ann Intern Med. 1973 Aug; 79(2):205-10.
- Amoodi HA, Makki F, Taylor M, Trites J, Bullock M, Hart RD. Lateral ectopic thyroid goiter with a normally located thyroid. Thyroid. 2010 Feb;20(2):217-20.
- 3. Sevinç AI, Unek T, Canda AE, Guray M, Kocdor MA, Saydam S, Harmancioglu O. Papillary carcinoma arising in subhyoid ectopic thyroid gland with no orthotopic thyroid tissue. Am J Surg. 2010 Jul;200(1):e17-8.
- Chawla M, Kumar R, Malhotra A. Dual ectopic thyroid: case series and review of the literature. Clin Nucl Med. 2007 Jan;32(1):1-5.
- Yang Y, Li Q, Qu J, Xiang Y, Pan Y, Liao Z, Zhang X. Ectopic intratracheal thyroid. South Med J. 2010 May;103(5):467-70.
- Scrofani R, Rossi RS, Antona C. Ectopic thyroid in the right ventricle. J Cardiovasc Med (Hagerstown). 2011 Sep:12(9):689-91.
- Cassol CA, Noria D, Asa SL. Ectopic thyroid tissue within the gall bladder: case report and brief review of the literature. Endocr Pathol. 2010 Dec;21(4):263-5.
- **8.** Mansberger AR Jr, Wei JP. Surgical embryology and anatomy of the thyroid and parathyroid glands. Surg Clin North Am. 1993 Aug;73(4):727-46.
- Paresi RJ Jr, Shah D. Hashimoto's thyroiditis presenting as an enlarging submandibular mass in a patient with a lingual thyroid. Otolaryngol Head Neck Surg. 2005 May;132(5):806-8.
- Okstad S, Mair IW, Sundsfjord JA, Eide TJ, Nordrum I. Ectopic thyroid tissue in the head and neck. J Otolaryngol. 1986 Feb;15(1):52-5.
- Hollander EJ, Visser MJ, van Baalen JM. Accessory thyroid gland at carotid bifurcation presenting as a carotid body tumor: case report and review of the literature. J Vasc Surg. 2004 Jan;39(1):260-2.